Case Reports

Biliopleural fistula with cholethorax

A rare complication of percutaneous transhepatic biliary drainage

Hamad H. Al-Qahtani, CABS, FRCS.

ABSTRACT

يؤدي الناسور الصفراوي الجنبي إلى تجمع الصفراء في الصدر وهو اختلاط نادر الحدوث للتصريف الصفراوي عبر الكبد. ويكون العلاج المثالي لهذا الاختلاط بالعلاج التحفظي حيث يتوقف هذا الناسور تلقائيا عند معظم المرضى ولكن في بعض الحالات المعقدة من العمر 35 سنة مُصاب بناسور صفراوي جنبي مع وجود الصفراء في جوف الصدر. وبعد إجراء التصوير الصفراوي عبر الكبد، شكا الريض من ضيق في التنفس ووجود ألم صدري في الجهة اليمنى معال بعد نزع قسطرة التصريف. وقد أظهرت صورة الصدر الإشعاعية وجود انصباب جنبي شديد وتم التأكد من التشخيص عندما تم سحب سوائل خضراء داكنة اللون من الجوف الجنبي حيث كان تركيز البيلروبين فيها عالياً. وتم علاج الحالة مبدئياً بوضع أنبوب في الصدر للتصريف بشكل ناجح، كما وأُجري للمريض تنظير بالفيديو للصدر، وسوف تتم مناقشة طرق معاجة الناسور الصفراوي الجنبى، وكذلك مناقشة المقالات الطبية المتعاقة بذلك.

Biliopleural fistula leading to cholethorax formation is a rare complication of percutaneous transhepatic cholangiography (PTC). Ideally it should be treated conservatively as it closes spontaneously in most patients. However, in complicated cases it may require surgical intervention. We report a 35-year-old male with right biliopleural fistula with cholethorax following PTC. The patient complained of shortness of breath, right pleuritic chest pain, and cough after removal of PTC catheter. Chest radiograph showed an extensive right pleural effusion. The diagnosis was confirmed by drainage of dark green pleural fluid with high bilirubin content. The initial treatment with chest tube and drainage was unsuccessful. He underwent video assisted thoracoscopic intervention. Diagnostic modalities and management options for biliopleural fistula are discussed along with a review of literature.

Saudi Med J 2011; Vol. 32 (11): 1189-1192

From the Department of Surgery, Collage of Medicine, King Saud University, Riyadh, Kingdom of Saudi Arabia.

Received 5th May 2011. Accepted 20th June 2011.

Address correspondence and reprint request to: Dr. Hamad H. Al-Qahtani, Department of Surgery, Collage of Medicine, King Saud University, PO Box 7805, Riyadh 11472, Kingdom of Saudi Arabia. Tel. +966 (1) 2074787. Fax. +966 (1) 2075655. E-mail: Hamad_qah@hotmail.com

D iliopleural fistula and the formation of bilious pleural Beffusion or cholethorax is a rare complication of percutaneous transhepatic cholangiography (PTC).^{1,2} It occurs when the pleural cavity is traversed during the percutaneous procedure to gain access to the biliary tract. The fistula usually closes spontaneously. However, in complicated cases it may require surgical intervention.^{3,4} Here, a rare case of biliopleural fistula with cholethorax after PTC is presented in which the treatment was initially conservative followed by video assisted thoracoscopic intervention. Our objective in presenting this case is to increase the awareness of physicians and interventional radiologists of this rare complication that may lead to significant morbidity and even mortality. A brief review of the literature is also presented.

Case Report A 35-year-old patient presented to Emergency Department (ED) complaining of right upper quadrant abdominal pain associated with yellowish discoloration of sclera, dark urine, and pale stool since 4 months. One year ago, he underwent cholecystectomy complicated by complete injury of the common hepatic duct, for which end-to-side hepaticojejunostomy was performed at that time. Physical examination revealed jaundiced skin and sclera with mild tenderness in the right upper quadrant of the abdomen. Laboratory values were as follows: white blood cell count (WBC) 9.5 x 10⁹/L, hemoglobin 13.2g/dL, platelet count 236 x 10⁹/L, aspartate aminotransferase (AST) 135 U/L, alanine aminotransferase (ALT) 176 U/L alkaline phosphatase (ALP) 436 U/L, total bilirubin 221 µmol/L, direct bilirubin 186 µmol/L, and a normal coagulation profile. Ultrasound (US) abdomen revealed marked intrahepatic biliary dilatation.

Patient underwent PTC under US guidance with insertion of an external biliary drainage catheter at the right mid-axillary line. Percutaneous transhepatic cholangiography showed severe stricture at the anastomotic site of previous hepaticojejunostomy. Percutaneous dilatation was unsuccessful (Figure 1). Three weeks later, after improvement of liver function

test (LFT), patient underwent surgical revision of the hepaticojejunostomy. Postoperative PTC on day 5 after surgery showed a free flow of contrast from the biliary tract to the roux loop of jejunum. Percutaneous transhepatic cholangiography tube was clamped on day 6 and removed on day 9 after the surgery. The patient was asymptomatic with almost a normal LFT and he was discharged the following day. Seven days after discharge from the hospital, he returned to the ED complaining of right sided pleuritic chest pain, shortness of breath, and cough. Physical examination revealed a temperature of 38.2°C, and diminished breath sounds in the right side of the chest. Laboratory studies revealed WBC of 12.9 x 10⁹/L with a normal LFT. Chest radiograph showed an extensive right pleural effusion (Figure 2). Pigtail catheter was inserted immediately in the right pleural space under US guidance with drainage of 1345 ml dark green fluid (bile) (Figure 3) followed immediately by insertion of a 28F chest tube connected to underwater seal suction. Biochemical analysis of pleural fluids revealed: total bilirubin 287 umol/L, and direct bilirubin 198 umol/L. Chest pain and shortness of breath were relieved after drainage of large amount of bilious pleural fluid. Hepatobiliary scintigraphy was carried out on day 5 after admission showed prompt hepatic uptake and excretion of radioisotope into the intestine without delay and no evidence of radioisotope in the right hemithorax (Figure 4). Based on the clinical findings and a pleural fluid/serum ratio of total bilirubin more than one, diagnosis of biliopleural fistula with cholethorax was made.² Cultures of the pleural fluid was positive for Escherichia coli which was sensitive to Cefuroxime. Antibiotics (Cefuroxime) were administered and drainage maintained. Initially the drainage was 150 to 200 ml/day then it diminished over 11 days after admission. Patient continued to have spikes of fever. He underwent CT scan chest which showed significant right pleural effusion with collapse of the lower lobe of right lung (Figure 5). He underwent video assisted thoracoscopic evacuation of the pleural

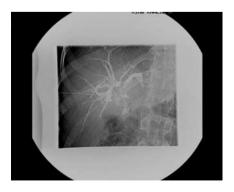

Figure 1- Image of the percutaneous transhepatic cholangiography showing dilated intrahepatic bile ducts with stricture at the site of previous hepaticojejunostomy.

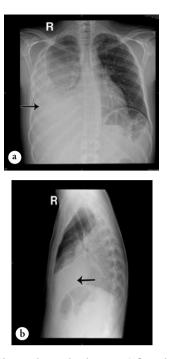

Figure 2 - Chest radiographs showing a) frontal extensive pleural effusion (arrow) and b) lateral extensive pleural effusion (arrow).



Figure 3 - Thoracentesis fluid demonstrating dark green color (bile).

*	
ANT 50 MIN 1 KK951926 29Maz2010	RTLAT HEPATO HIDA SCAN
5	
1	
60M ANT 1	

Figure 4 - Hepatobiliary scintigraphy showed excretion of the radioisotope to the roux loop of jejunum (arrow) with no evidence of radioisotope in the right hemithorax.

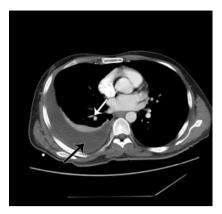

Figure 5 - A computed tomography scan showing right pleural effusion (black arrow) with mild adjacent collapse of the lower lobe of right lung (white arrow).

effusion, decortications, and insertion of 2 chest tubes. This was followed by complete cessation of drainage and a normal chest radiograph within one week. Chest tubes were removed and patient was discharged. During the follow up in the outpatient department 4 months after discharge from the hospital, the patient remains asymptomatic with a normal chest radiograph and laboratory values.

Discussion. Biliopleural fistulais a rare complication following PTC. It has also been reported after percutaneoustranshepaticcholangioscopy,⁵percutaneous transhepatic gallbladder drainage,6 percutaneous radiofrequency ablation of metastatic colon cancer in the liver,⁷ transarterial chemoembolization in a patient with large HCC,⁸ and blunt and gunshot thoraco-abdominal trauma.^{9,10} Percutaneous transhepatic cholangiography with biliary drainage is used in patients with obstructive jaundice where ERCP is inappropriate or has been unsuccessful. It involves the percutaneous cannulation and placement of drainage catheter to decompress the obstructed biliary tract. The potential for pleurobiliary fistula and cholethorax formation exists because the pleural cavity can be traversed during the procedure of PTC to gain access to the biliary tract. Elevated pressure gradient in the biliary tract, could drive the bile to leak back into the pleural cavity.⁵ The likelihood of fistula formation between the biliary tract and pleural cavity increases with the duration of catheter in place.² In this patient who presented with obstructive jaundice, the PTC catheter remained for more than 4 weeks in place which may have contributed to fistula and cholethorax formation. Early diagnosis of biliopleural fistula can reduce complications which may require surgery.² It should be suspected in any patient developing right sided pleural effusion after PTC. Patients usually present with right sided pleuritic chest pain and shortness of breath with or without fever. Fluid (bile) collection in the pleural cavity can be identified by chest radiograph, ultrasound, CT, and radionuclide scan.³ Thoracentesis will confirm the diagnosis by demonstrating the bile in the pleural fluid with bilirubin level higher than that in the serum.² In this patient the drained fluid was dark green (bile) with bilirubin level of 287 µmol/L. Essential steps in the management of biliopleural fistula and cholethorax include rapid thoracentesis, analgesia, correction of the underlying cause of the fistula, and treatment of infective complications.³ Early endoscopic or percutaneous biliary drainage is important for successful management of biliopleural fistula.² Endoscopic drainage was precluded in our patient because of the previously performed end-toside hepaticojejunostomy. Furthermore, in this patient hepatobiliary scintigraphy showed excretion of the radioisotope to the intestine without delay and there was no evidence of radioisotope in the right hemithorax. This indicated no obstruction at the hepaticojejunostomy site, and a possibility for spontaneous closure of the biliopleural fistula. Drainage of pleural cavity can be carried out conservatively by thoracostomy drainage tube. However, it may warrant surgical intervention (open or video-assisted thoracic surgery) in complicated cases.⁴ In this patient, the initial attempts to drain the pleural effusion with pigtail catheter and chest tube were unsuccessful. The patient then underwent video assisted thoracic surgery with drainage of the pleural effusion, pleural decortications and insertion of 2 chest tubes. The fistula healed in 2 weeks.

In conclusion, biliopleural fistula with cholethorax should be suspected in a patient who develop right sided pleural effusion after PTC. This complication should initially be treated conservatively. Surgical treatment should be offered if the conservative treatment has failed.

References

- 1. Turkington RC, Leggett JJ, Hurwitz J, Eatock MM. Cholethorax following percutaneous transhepatic biliary drainage. *Ulster* 2007; 76: 112-113.
- 2. Srange C, Allen ML, Freedland PN, Cunningham J, Sahn SA. Biliopleural fistula as a complication of percutaneous biliary drainage: experimental evidence for pleural inflammation. *Am Rev Respir Dis* 1988; 137: 959-961.
- Singh B, Moodley J, Sheik-Gafoor MH, Dhooma N, Reddi A. Conservative Management of thoracobiliary Fistula. *Ann Thorac Surg* 2002; 73: 1088-1091.
- Yong ML, Joyce JM, Weinberg LM, Christie NA. Biliary pleural fistula detected by hepatobiliary scintigraphy. *Clin Nucl Med* 2005; 30: 281-283.

- De Meester X, Vanbeckevoort D, Aerts R, Van Steenbergen W. Biliopleural fistula as a late complication of percutaneous transhepatic cholangioscopy. *Endoscopy* 2005; 37: 183.
- Lee MT, Hsi SC, Hu P, Liu KY. Biliopleural fistula: a rare complication of percutaneous transhepatic gallbladder drainage. *World J Gastroenterol* 2007; 13: 3268-3270.
- Pende V, Marchese M, Mutignani M, Polinari U, Allegri C, Greco R, et al. Endoscopic management of biliopleural fistula and biloma after percutaneous radiofrequency ablation of liver metastasis. *Gastrointest Endosc* 2007; 66: 616-618.
- Delis SG, Karakaxas D, Bakoyiannis A, Paraskeva K, Dervenis C. Pleurobiliary fistula, a rare complication of hepatocellular carcinoma after locoregional chemotherapy: a case report. *Cases* J 2009; 2: 7992.
- 9. Brunaud L, Sebbag H, Bresler L, Tortuyaux JM, Boissel P. Left hepatic duct injury and thoracobiliary fistula after abdominal blunt trauma. *Hepatogastroenterology* 2000; 47: 1227-1229.
- Ball CG, Trexler S, Rajani RR, Vercruysse G, Feliciano DV, Nicholas JM. Importance of liver drainage in biliarybronchopleural fistula resulting from thoracoabdominal gunshot injury. *Can J Surg* 2009; 52: E12-E13.

Related topics

Leuenberger M, Braunwalder J, Schmid RA, Stanga Z. Spontaneous bilateral chylothorax with fatal outcome in a patient with melorheostosis. *Saudi Med J* 2008; 29: 1666-1668.

Shawki HB, Muhammed SM, Reda AN, Abdulla TS, Ardalan DM. Pulmonary lymphangioleiomyomatosis. *Saudi Med J* 2007; 28: 131-134.

Kabbani MS, Giridhar S, Elbarbary M, Elgamal MA, Najm H, Godman M. Postoperative cardiac intensive care outcome for Down syndrome children. *Saudi Med J* 2005; 26: 943-946.

Madaniah AA. Spontaneous idiopathic chylothorax in adults. *Saudi Med J* 2005; 26: 145-146.