Original Article

Computed tomography evaluation of renal artery morphometry in adults

The impact of age and gender

Elrashed Abd Elrahim, PhD.

ABSTRACT

الأهداف: قياس الشرايين الكلوية السليمة في المجتمع السعودي عن طريق الأشعة المقطعية للأوعية الدموية بواسطة وسيط التباين.

المنهجية: أُجريت هذه الدراسة المرجعية في 50 مريض خضعوا لفحوصات الأشعة المقطعية لشرايين الكلي السليمة، في الفترة من اكتوبر2017م وحتي مارس 2018م. تم جمع المعلومات من مستشفي الملك عبدالعزيز التخصصي ومستشفي الملك فيصل في مدينة الطائف، ومعلومات المريض عبارة عن: النوع، العمر، وصور الاشعة المقطعية للشرايين الكلوية باستخدام مخطط جمع بيانات مخصص لهذا الغرض. وتم حذف اسم المريض للدواعي السرية.

النتائج: أوضحت الدراسة زيادة في محيط الشرايين الكلوية بنسبة 0.4 ملم بعد سن العشرين سنة، مع ثبات في قياسات طول وعرض وعمق الشرايين الكلوية في العمر من 30 الي 51 سنة. وأوضحت الدراسة نقصان في قياس طول الشرايين الكلوية بنسبة 0.4 ملم ولا تغيير في العرض في العمر من 60 إلى 70 سنة.

الخلاصة : خلصت الدراسة الي أن هنالك زيادة في قياسات الشرايين الكلوية بعد سن العشرين سنة وهنالك نقصان في الطول في العمر بين ال60 إلي 70 سنة مع ثبات في العمق .

Objectives: To determine the effect of age and gender on diameters and lengths of the renal arteries.

Methods: This is a retrospective study. A total of 50 asymptomatic volunteers were selected randomly and scanned by multi-detector CT to assess the diameters and lengths of the renal arteries. The study conducted at King Abdulaziz Specialized Hospital (KAASH) and King Faisal Hospitals, Taif, Saudi Arabia between October 2017 and March 2018. The lengths and diameters of the main arteries were measured and compared to age and gender of the participants.

Results: The mean length of right renal artery was significantly longer than the left one $(4.47\pm.70 \text{ versus} 3.714\pm.68 \text{ cm}, p<0.001)$. Length of right and left renal arteries were significantly higher in males than

females (p=0.02 and p=0.03). Diameters of both left and right renal arteries were higher in males than females (5.482±1.37 versus 5.288±1.09 cm, and 5.544±1.14 versus 5.188±1.05 cm). The diameters of renal arteries varied significantly with age, specifically in elders (p=0.001).

Conclusion: The mean length and mean diameter were significantly different between females and males, and between left and right main renal arteries. Age and gender have a significant impact on the length and diameters of main renal arteries.

Keywords: renal arteries, computerized tomography, diameters, males, females

Saudi Med J 2020; Vol. 41 (1): 34-37 doi: 10.15537/smj.2020.1.24795

From the Department of Radiological Sciences, College of Applied Medical Sciences, Taif University, Taif, Kingdom of Saudi Arabia.

Received 23rd March 2019. Accepted 26th November 2019.

Address correspondence and reprint request to: Dr. Elrashed Abd Elrahim, Department of Radiological Sciences, College of Applied Medical Sciences, Taif University, Taif, Kingdom of Saudi Arabia. E-mail: rashidrahim1976@yahoo.com ORCID ID: https://orcid.org/00000-0002-8124-7974

The renal arteries are the suppliers of kidneys with oxygenated blood. They play an effective role in the circulatory system since they convey a significant amount of oxygenated blood supply to the kidneys.¹ The most common lesion that affects the renal arteries (RA) was stenosis which is the common cause of hypertension. The RAs might also be involved by atherosclerotic changes and aneurysm, which significantly affect the diameters.² Computed tomography (CT) is reliable



and accurate for demonstrating the morphology of the renal arteries. Computed tomography angiography has provided a unique diagnosis of cardiovascular diseases and management.^{3,4} Computed tomography angiography was utilized to assess several diseases of the renal vasculature.⁵ Aging was considered one of the most significant risk factor for many RA abnormalities. It was associated with vascular compliance and elevated vascular rigidity.⁶ It was reported that aging has a strong influence on narrowing of RA diameter.⁷

The ultimate aim of this study is to determine the impact of age and gender on the average diameter and length of the renal arteries using CT.

Methods. This study was a retrospective and analytical type conducted at King Abdulaziz Specialized Hospital (KAASH) and King Faisal Hospitals, city, Saudi Arabia for 50 asymptomatic participants, between 2015 and 2016. The participants were investigated by CT angiography to assess the RAs. Data collection sheet was designed to gather the demographic data such as age and gender. The participants are selected from the donor in the renal transplantation process.

An expert radiologist interprets the CT images and analyzed all measurements and findings of the RAs. Patients with abnormal renal findings or previous renal surgery were excluded from the study. Oral consent was taken from the patients. This study was approved by the ethics committee of Taif University, Taif, Saudi Arabia.

Statistical analysis. The data has been analyzed using the software Statistical Package for Social Sciences Version 23 (Version 22.0. Armonk, NY: IBM Corp.). Descriptive and quantitative data were displayed as mean±standard deviation. Continuous variables were analyzed using the student independent t-test, and one-way Analysis of Variance tests to compare diameters and lengths of RAs with males and females and among age groups. *P*-value lesser than 0.05 was considered to be significant.

Results. Out of the 50 participants, 34 (68%) were males and 16 (32%) were females. The comparison of length and diametes between right and left RAs are shown in Table 1.

In males, the mean diameter of the right RA was 5.482±1.37mm, and left RA was 5.288±1.09 mm. The diameters were higher in males than females without significant difference. In males, the mean length of right RA was 4.618±.64mm and of left RA was 4.156± .69 mm. A significant difference of mean lengths of both left and right RAs was observed between females and males (Table 2).

Table 3 summarizes the influence of age in diameters and lengths of RAs. There are significant differences among the age groups (p<0.001). It was observed that the diameters increased in the age group of 36-55 years and decreased in 56-75 years old and 76 to 90 years.

Figure 1 and Figure 2 showed the variation of length of RAs and gender differences.

Discussion. Aging was a risk factor that influences the diameter of RA. Advanced CT plays a useful role for delineating anatomical structures, specifically the morphology the RA that helps in clinical and diagnosis decision. In this study, we determined the impact of age and gender on length and diameters of the RAs.

The current study revealed that there was a significant difference in length and diameters between left and right RAs. It was observed that the width of the right RA was significantly lesser than that of the left. Our results are in agreement with the findings reported by Saldarriaga et al⁸ that the right RA diameter was significantly lesser than the left RA. A study performed by Tarzamni et

 Table 1 - Comparison of length and diameters between right and left renal arteries.

Variables	Right	Left	P-values	
Length renal artery(cm)	4.47 ± 0.70	3.714 ± 0.68	< 0.001	
Width renal artery (mm)	5.42 ± 1.28	5.43 ± 1.12	0.95	

Table 2 - Comparison of mean length and diameters of renal arteries in males and females

Variables	Male (n=34)	Female (n=16)	<i>P</i> -values	95% Confidence interval of the difference
Length of right renal artery (cm)	4.618 ± 0.64	4.156 ± 0.69	0.03	0.0494 - 0.8734
Width of the right renal artery (mm)	5.482 ± 1.37	5.288 ± 1.09	0.62	-0.593 - 0.982
Length of the left renal artery (cm)	3.871 ± 0.66	3.381 ± 0.64	0.02	0.093 - 0.8861
Width of the left renal artery (mm)	5.544 ± 1.14	5.188 ± 1.05	0.28	-0.323 - 1.036

Age groups (years)	Mean length of right RA (cm)	Mean diameter of right RA (mm)	Mean length of left RA (cm)	Mean diameter of left RA (mm)	Significance between groups (p-value)
16-35	4.59 ± 0.79	5.60 ± 1.42	3.97 ± 0.6879	5.55 ± 1.32	0.001
36-55	4.49 ± 0.78	5.61 ± 1.30	3.56 ± 0.7187	5.6429 ± 1.01	
56-75	4.42 ± 0.37	5.10 ± 1.20	3.75 ± 0.67	5.10 ± 0.88	
76-90	4.19 ± 0.68	5.00 ± 1.00	3.27 ± 0.33	5.1429 ± 1.07	

Table 3 - The impact of age on diameters and lengths of the renal arteries

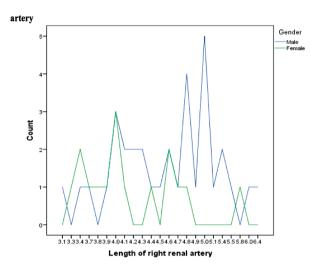

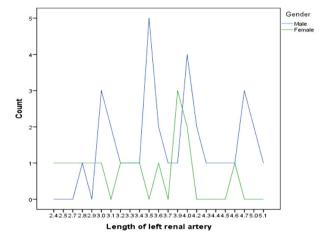

Figure 1 - Measurement of the length of right renal arteries in males and females.

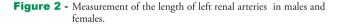

al, who used a multi-slice CT scan reported that the diameter of right RA was smaller than the left RA (p=0.35).⁹ It was noted that the mean length of the right RA in the current study was significantly longer than the mean length of the left RA (p<0.001) (Table 1). In a previous study, it was reported that the mean length of the right RA was longer than the left RA (p=0.002).¹⁰ This is attributed to the location of the abdominal aorta (AA) to the left median sagittal plane in the abdominal cavity and the long path of the RA on the right side, as reported by previous studies.^{8,10,11}

The present study revealed that gender differences significantly influenced the lengths and diameters of RAs. It was observed that the length of the right and left RAs were significantly longer in males than females (p=0.03 and p=0.02). The diameters of RAs were higher in males than females. The results of the study were

Disclosure. Authors have no conflict of interests, and the work was not supported or funded by any drug company.

consistent with previous studies⁷ that show that the lengths and widths of RAs were smaller in males than males. The gender variation in renal measurements was attributed to the relatively large body habitus of males compared to females.¹³

Aging is established to cause vascular compliance and increased vascular rigidity.¹⁴ It was observed that mean diameters of both renal arteries was significantly reduced in advanced age groups (56-75 and 76-90 years old) (*p*<0.001), while it increased in the age groups between 36 and 55 years. Many authors studied the influence of age on diameters of RA. A study stated that a strong correlation was found between age and narrowing of renal RAs diameters.¹⁵ The increase in diameter in adults is attributed to increased physical activity and consequently elevated cardiac output.¹⁶ The reduction in luminal diameter of RA with advancing age is probably due to the progressive thickening of the internal intima layer increase in the collagen matrix in the renal arterial wall.⁷

Study limitation. Limitation of this study was the small sample size, and the authors could not follow-up

all the abnormalities that affect the morphology of the RAs. Further studies are recommended with a larger sample size to confirm the initial results of this study.

In conclusion, there was a significant difference of length and diameter between left and right RAs. Widths and lengths both arteries were significantly different between males and females. Significant reduction of diameters of RAs was attributed to aging.

Acknowledgment. I would like to express my gratitude too all my colleague who helped me during the study period. Also to Dr. Hamid Osman, for his encouraging words to carry out this study. And also I would like to acknowledged King Abdulaziz Hospital Specialist, Taif, Saudi Arabia for their collaboration during data collection. We would also like to thank Scribendi for the English Language editing of the manuscript.

References

- Ozkan U, Tercan F, Oguzkurt L, Koc Z, Kizilkilic O, Koca N. Renal artery origins and variations: Angiographic evaluation of 855 consecutive patients. *Diag Int Radiol* 2005; (4): 183-186.
- Kem L, Daniel F. Renin-dependent aberrant hypertension caused by nonfocalstenotic aberrant hypertension. *Am Heart Assoc* 2005; 2: 380-385.
- Kalender W, Seissler W, Klotz E, Vock P. Spiral volumetric computed tomography with single-breath-hold technique, continuous transport, and continuous scanner rotation. *Radiology* 1990; 176: 181-183.
- Crawford CR, King KF. Computed tomography scanning with simultaneous patient translation. *Med Phys* 1990; 17: 967-982.
- Urban BA, Ratner LE, Fishman EK. 3-dimensional volumerendered computed tomography angiography of the renal arteries and veins: Normal anatomy, variants, and clinical applications. *Radiographics* 2001; 21: 373-386; questionnaire 549-555.

- Glasser SP, Arnett DK, McVeigh GE, Finkelstein SM, Bank AJ, Morgan DJ, et al. Vascular compliance and cardiovascular disease: A risk factor or a marker? *American Journal of Hypertension* 1997; 10: 1175-1189.
- Mohiuddin M, Manzoor A, Ali M, Hassan N. Analysis of renal artery morphometery in adults: A study conducted by using MDCTA. *Pak J Med Sci* 2017; 33: 943-947.
- Saldarriaga B, Pinto SA, Ballesteros LE. Morphological expression of the renal artery: a direct anatomical study in a Colombian half-caste population. *Int J Morphol* 2008; 26: 31-38.
- 9. Tarzamni MK, Nezami N, Rashid RJ, Argani H, Hajealioghli P, Ghorashi S. Anatomical differences in the right and left renal arterial patterns. *Folia Morphologica* 2008; 67: 104-110.
- Palmieri BJ, Petroianu A, Silva LC, Andrade LM, Alberti LR. Study of arterial pattern of 200 renal pedicle through angiotomography. *Rev Col Bras Cir* 2011; 38: 116-121.
- Atif M, Ahmed S, Gobran HA. Morphometric Study Of The Renal Arteries In Saudi Population From Aseer Region Using 3-D MDCT Angiography. Journal of American Science 2013; 9: 10-15.
- Turba UC, Uflacker R, Bozlar U, Hagspiel KD. Normal renal arterial anatomy assessed by multidetector CT angiography: are there differences between men and women? *Clin Anat* 2009; 22: 236-242.
- 13. Bauer JH, Reams GP, Wu Z: The aging hypertensive kidney: pathophysiology and therapeutic options. *Am J Med* 1991; 90: 21S-27S.
- Lorenz EC, Vrtiska TJ, Lieske JC, Dillon JJ, Stegall MD, Li X, et al. Prevalence of renal artery and kidney abnormalities by computed tomography among healthy adults. *Clin J Am Soc Nephrol* 2010; 5: 431-438.
- 15. Weinstein JR, Anderson S. The aging kidney: physiological changes. *Adv Chronic Kidney Dis* 2010; 17: 302-307.
- Ridout SJ, Parker BA, Smithmyer SL, Gonzales JU, Beck KC. Proctor DN. Age and sex influence the balance between maximal cardiac output and peripheral vascular reserve. *J Appl Physiol* 2010; 108: 483-489.