## Diffuse alveolar hemorrhages and hemorrhagic pleural effusion after thrombolytic therapy with streptokinase for acute myocardial infarction

Muhammad Ayyub, MBBS, MRCP (UK), Shahid Barlas, MBBS, FRCPE, Mohammad Iqbal, MBBS, MRCPI, Samira M. Khurshid, MD, ARAB BOARD.

## ABSTRACT

Thrombolytic therapy with streptokinase is commonly used in acute myocardial infarction and has markedly reduced morbidity and mortality from this condition. However, it can cause various hemorrhagic and immunological complications. We report a patient who developed diffuse pulmonary hemorrhages and bilateral hemorrhagic pleural effusion after thrombolytic therapy with streptokinase for acute myocardial infarction. This was recognized by a drop of hematocrit, pulmonary infiltrates, hemorrhagic pleural effusion and hypoxemia. The diagnosis was confirmed by demonstration of iron-laden macrophages (siderophages) in bronchoalveolar lavage. The patient required mechanical ventilation and recovered successfully. This combination of pulmonary hemorrhages and hemorrhagic pleural effusion following streptokinase therapy is extremely unusual and has not been reported previously.

Saudi Med J 2003; Vol. 24 (2): 217-220

**T** hrombolytic therapy with streptokinase is used in the treatment of acute myocardial infarction, pulmonary embolism, recent severe deep venous thrombosis and occluded arteriovenous cannula.<sup>1-7</sup> However, this therapy may be associated with serious side effects. Among them bleeding is the most serious complication of thrombolytic therapy.<sup>8-10</sup> Pulmonary hemorrhages are extremely uncommon and only few cases have been described in literature.<sup>11-14</sup> We describe a young male patient who developed bilateral hemorrhagic pleural effusion and diffuse alveolar hemorrhages after receiving thrombolytic therapy with streptokinase for acute myocardial infarction. To the best of our knowledge this combination of alveolar hemorrhages

and hemorrhagic pleural effusions with streptokinase therapy has not been reported previously.

**Case Report.** A 35-year-old male taxi driver presented to emergency room (ER) with retrosternal chest pain and sweating for the last 4 hours before presentation. He was not known diabetic or hypertensive, but had been a heavy cigarette smoker for many years. On examination he was sweaty and appeared to be in distress. His pulse was 70/minute regular and blood pressure (BP) was 60/40 mm Hg. Examination of heart, chest, abdomen and nervous system was unremarkable. His electrocardiogram

From the Department of Internal Medicine, King Abdul-Aziz Hospital and Oncology Center, Jeddah, Kingdom of Saudi Arabia.

Received 11th August 2002. Accepted for publication in final form 30th September 2002.

Address correspondence and reprint request to: Dr. Muhammad Ayyub, Consultant Internist, King Abdul-Aziz Hospital and Oncology Center, PO Box 31467, Jeddah 21497, Kingdom of Saudi Arabia. Tel. +966 (2) 637555/54304085. Fax. +966 (2) 6379442. E-mail: drayyub@hotmail.com

carried out in ER was suggestive of acute inferior and right ventricular infarction. Cardiac enzymes were also significantly elevated. His hemoglobin (Hb) was 15 gm/dl, hematocrit (HCT) 43.8%, white blood cells were 19 x 10<sup>3</sup>/uL and platelets were 253 x 10<sup>3</sup>/uL. Other investigations including urea, creatinine, electrolytes, liver function tests, prothrombin time (PT), partial thromboplastin time (PTT), arterial blood gases and lipid profile were within normal limits. Chest x-ray was also normal. In ER he received intravenous (IV) morphine and metclopramide for pain relief and was started on IV fluids with normal saline. After normalization of his BP, he was given thrombolytic therapy with 1.5 MIU of streptokinase over one hour and shifted to coronary care unit for further management. After few hours the patient developed severe shortness of breath at rest. He was tachypnoeic with a respiratory rate of 30/min and had bilateral inspiratory crepitations. His oxygen saturation dropped to 90% on 4L of oxygen /minute. Chest x-ray revealed fluffy shadows in both lung fields and bilateral pleural effusions with normal cardiac size (Figure 1). He was initially diagnosed as having left ventricular failure and started on diuretic therapy. His condition became progressively worse and he was mechanically ventilated. An echocardiogram revealed a normal left ventricular wall motion with an ejection fraction of 73%. His central venous pressure was 12 cm H<sub>2</sub>O and capillary wedge pressure was 15 mm Hg. Ventilation perfusion scan was of low probability for pulmonary embolism. Diagnostic pleural tapping revealed hemorrhagic aspirate. His Hb dropped to 10.5 gm/dl with HCT of 33% and platelets 170 x 10<sup>3</sup> u/L (Table 1). Serology for hepatitis B surface antigen, anti-hepatitis C virus, anti-nuclear factor and rheumatoid factors were negative. Blood, urine and sputum culture were negative. Computerized tomogram of chest showed multiple partially homogeneous opacities in both lung fields with bilateral pleural effusions (Figure 2). Patient was suspected with diffuse alveolar hemorrhages and hemorrhagic pleural effusions secondary to thrombolytic therapy with streptokinase.

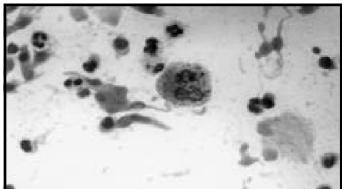

Figure 1 - Chest x-ray showing bilateral infiltrates and pleural effusions.

218

Profile	On admission	Day 3	Day 10
Hemoglobin (gm/dl)	15	10.9	12
Hematocrit (%)	43.8	33	39
Platelets x103/UL	253	190	264
PT (sec)	16 (control 16 sec)	22 (control 15 sec)	16.3 (control 15 sec)
PTT(sec)	32 (control 29 sec)	66 (control 29 sec)	30 (control 31.5 sec)

**Table 1** - Profile of laboratory investigation during the course of illness.

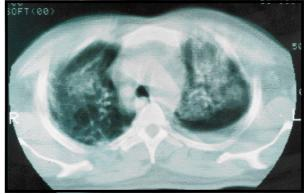

Figure 2 - Computerized tomogram of the chest (lung window) showing bilateral partially homogenous opacities and pleural effusions.

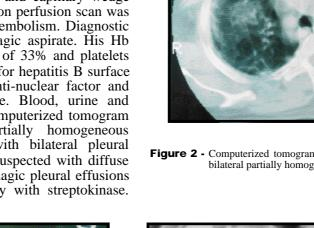

He was continued on mechanical ventilation. Right intercostal tube was inserted and drained one liter of hemorrhagic fluid. Left sided pleural effusion was small in amount and did not require aspiration. Bronchoscopy was arranged and revealed normal anatomy of bronchial tree. Transbronchial biopsies showed normal histology. However, bronchoalveolar lavage (BAL) was teaming with iron laden macrophages (Figure 3) confirming the diagnosis of diffuse intra alveolar hemorrhages secondary to thrombolytic therapy. Bronchoalveolar lavage culture was negative. One week after admission patient's ventilatory parameters began to improve. He was weaned off from ventilator and extubated. Intercostal tube was removed. His condition remained satisfactory and was shifted to the general ward. Repeated full blood count showed a Hb of 12 gm/dl with HCT of 39% (Table 1). He continued to make good progress and was discharged home one week later in a stable condition.

**Discussion**. Thrombolytic with therapy streptokinase is recommended to be used in acute arterial thromboembolism, myocardial acute infarction, pulmonary thromboembolism, clearance of occluded arteriovenous cannula, and acute deep venous thrombosis.<sup>1-7</sup> However, it is most often used in the treatment of myocardial infarction either alone or followed by heparin infusion for a variable period of time.<sup>1-4</sup> The benefit of this therapy for improving patient's survival has proved beyond doubt in many clinical trails.<sup>4,15</sup> There are many adverse effects and complications associated with streptokinase therapy. Common complications include bleeding, hypotension, fever, allergic reactions and strokes.<sup>8-10,16</sup> Hemorrhage is perhaps the most serious and potentially fatal complication of this form of therapy. This is usually due to alteration of hemostatic status of patients secondary to lysis of intravascular fibrin. Common sites of bleeding include oozing from venepuncture sites, hematoma formation after intra muscular injections, ecchymosis and gingival bleeding.<sup>8-9</sup> Rarely severe spontaneous bleeding can occur as intra cerebral, retroperitoneal, pericardial, genitourinary or gastrointestinal bleeding.<sup>8-10</sup> Hemorrhagic cardiac tamponade, myocardial rupture and splenic bleeding are also reported with increasing frequency.<sup>17,18</sup> In fact some recent studies have reported cerebral bleeding from thrombolysis in up to 2% of cases.<sup>19</sup> Risk factors for hemorrhage in patients receiving thrombolytic therapy include the use of heparin or oral anticoagulants, patient's weight less than 70 kg, age over 65 year, female gender, African ancestry, use of invasive management strategies and history of hypertension and diabetes.<sup>20-22</sup> The risk of non-cerebral bleeding was greater after streptokinase than accelerated tissue plasminogen activator (TPA). However, the risk of intracerebral hemorrhage was greater after accelerated TPA in Global Utilization of Streptokinase and Tissue Plasminogen Activator for Occuluded Coronary Arteries-I trial.<sup>16</sup> The reason for this differential effect on

cerebral verses non-cerebral bleeding is not entirely obvious. Pulmonary hemorrhagic complications are extremely unusual and only few cases of diffuse alveolar hemorrhages have been described as discovered by a Medline search.<sup>11-14</sup> No patient has previously been reported to have hemorrhagic pleural effusion secondary to thrombolytic therapy. Masip et al<sup>11</sup> reported a patient who developed pulmonary hemorrhages following streptokinase therapy for acute myocardial infarction. The diagnosis was made on the basis of his presentation hemoptysis, anemia, with progressive bilateral pulmonary infiltrates and severe acute respiratory failure. In another report Yigla et al<sup>12</sup> described a 66-year-old man who developed severe diffuse alveolar hemorrhages after streptokinase therapy for acute myocardial infarction. The diagnosis was established by his presentation with hemoptysis, anemia, hypoxemia, bilateral alveolar infiltrates and markedly increased carbon monoxide saturation capacity. Both patients recovered uneventfully after conservative treatment although one patient required mechanical ventilation for a few days. Awadh et al<sup>13</sup> also described a patient who developed pulmonary hemorrhage after thrombolytic therapy for acute myocardial infarction. The diagnosis in this patient was confirmed by autopsy. Our patient was unique as he had diffuse alveolar hemorrhages as well as bilateral hemorrhagic pleural effusion secondary to thrombolytic therapy with streptokinase. The diagnosis was suspected when he failed to respond to diuretic therapy and was confirmed by a drop in HCT, marked hypoxemia requiring ventilatory support, bilateral pulmonary infiltrates, hemorrhagic pleural effusion and demonstration of siderophages in BAL after bronchoscopy. The patient was managed conservatively and required general supportive care and mechanical ventilation for a few days. He made an uneventful recovery and discharged home in a stable condition. The exact pathogenesis of this potentially fatal complication is not obvious. Some authors have proposed that an immunological reaction to a highly antigenic agent such as streptokinase may be responsible for pathogenesis.<sup>11</sup> A pre-existing pulmonary infection or presence of heart failure may be additional risk factor to predispose this complication.<sup>14</sup> In conclusion, this is the first case report of combined alveolar hemorrhages and bilateral hemorrhagic pleural effusion secondary to thrombolytic therapy with streptokinase, and to the best of our knowledge has not been reported previously. We highlight the significance of recognition of this rare complication in patients receiving thrombolytic therapy who develop a drop of HCT, pulmonary infiltrates or unexplained hypoxemia. The patients will recover with supportive treatment, if the condition is recognized in time.

## References

1. Anderson HV, Willerson JT, Thrombolysis in acute myocardial infarction. *N Eng J Med* 1993; 329: 703-709.

- 2. Marder VJ, Sherry S. Thrombolytic therapy: current status. N Eng J Med 1988; 318: 1585-1595.
- 3. Hennekens CH, O'Donnell CJ, Ridker PM, Marder VJ. Current issues concerning thrombolytic therapy for cute myocardial infarction. *J Am Coll Cardiol* 1995; 25 (7 Suppl): 18S-22S.
- 4. Second International Study of Infarct Survival: Collaborative Group. Randomized trail of intravenous streptokinase, oral Aspirin, both or neither among 17,187 cases of suspected acute myocardial infarction: ISIS-2. Lancet 1998; 2: 349-360.
- 5. Markel A, Manzo RA, Strandness DE Jr. The potential role of thrombolytic therapy in venous thrombosis. Arch Intern Med 1992; 152: 1265-1267.
- 6. O'Mera JJ 3rd, McNutt RA, Evans AT, Moore SM, Downs SM. A decision analysis of streptokinase plus heparin as compared with heparin alone for deep vein thrombosis. N Eng J Med 1994; 330: 1864-1869
- 7. Arcasory SM, Kreit JW. Thrombolytic therapy of pulmonary embolism: a comprehensive review of current evidence. Chest 1999; 115: 1695-1707
- Califf RM, Fortin DF, Tenaglia AN, Sane DC. Clinical risks of thrombolytic therapy. *Am J Cardiol* 1992; 69: 12A-20A.
   Braunwald E, Kloner RA. Myocardial reperfusion: a
- double-edged sword? J Clin Invest 1985; 76: 1713-1719.
- 10. Hillegass WB, Jollis JG, Granger CB, Ohman EM, Califf RM, Mark DB. Intracranial hemorrhage risk and new thrombolytic therapies in acute myocardial infarction. Am J Cardiol 1994; 73: 444-449.
- 11. Masip J, Vecilla F, Paez J. Diffuse pulmonary hemorrhage after fibrinolytic therapy for acute myocardial infarction. Int J Cardiol 1998; 63: 95-97.
- 12. Yigla M, Sprecher E, Azzam Z, Guralnik L, Kapeliovich M, Krivoy N. Diffuse alveolar hemorrhage following thrombolytic therapy for acute myocardial infarction. Respiration 2000; 67: 445-448.
- 13. Awadh N, Ronco JJ, Bernstein V, Gilks B, Wilcox P. Spontaneous pulmonary hemorrhage after thrombolytic therapy for acute myocardial infarction. Chest 1994; 106: 1622-1624.
- 14. Swanson GA, Kaeley G, Geraci SA. Diffuse pulmonary hemorrhage after streptokinase administration for acute myocardial infarction. Pharmacotherapy 1997; 17: 390-394.

- 15. Schroder R, Neuhaus KL, Leizorovicz A, Linderer T, Tebbe U. A prospective placebo-controlled double-blind multicenter trail of intravenous strptokinase in acute myocardial infarction (ISAM): long term mortality and morbidity. J Am Coll Cardiol 1987; 9: 197-203.
- 16. Gore JM, Granger CB, Simoons ML, Sloan MA, Weaver WD, White HD et al. Stroke after thrombolysis. Mortality and functional outcomes in the GUSTO-1 trial. Global use of strategies to Open Occluded Coronary Arteries. Circulation 1995; 92: 2811-2818.
- 17. Renkin J, de Bruyne B, Benit E, Joris JM, Carlier M, Col J. Cardiac tamponade early after thrombolysis for acute myocardial infarction: a rare but not reported hemorrhagic complication. JAm Coll Cardiol 1991; 17: 280-285.
- 18. Balnkenship JC, Indeck M. Spontaneous splenic rupture complicating anticoagulant or thrombolytic therapy. Am J Med 1993; 94: 433-437.
- 19. Gebel JM, Silla CA, Sloan MA, Granger CB, Mahaffey KW, Weisenberger J et al. Thrombolysis-related intracranial hemorrhage: a radiographic analysis of 244 cases from GUSTO-1 trail with clinical correlation. Global Utilization of Streptokinase and Tissue Plasminogen Activator for Occluded CoronaryArteries. Stroke 1998; 29: 563-569.
- 20. Brass LM, Lichtman JH, Wang Y Gurwitz JH, Radford MJ, Krumholz HM. Intracranial hemorrhage associated with thrombolytic therapy for elderly patients with acute myocardial infarction: results from the Cooperative Cardiovascular Project. Stroke 2000; 31: 1802-1811.
- 21. Barron HV, Rundle AC, Gore JM, Gurwitz JH, Penney J. Intracranial hemorrhage rates and effect of immediate beta bloker use in patients with acute myocardial infraction treated with tissue plasminogen activator. Participants in the National Registry of Myocardial Infraction-2. Am J Cardiol 2000; 85: 294-298.
- 22. Gurwitz JH, Gore JM, Goldberg RJ, Barron HV, Breen T, Rundle AC et al. Risk for intra cranial hemorrhage after tissue plasminogen activator treatment for acute myocardial infarction. Participants in the National Registry of Myocardial Infarction-2. Ann Intern Med 1998; 129: 597-604.