Clinical Quiz

Asymptomatic full term pregnant patient with a grossly abnormal chest radiograph

Abdullah A. Abba, FRCP, FCCP.

ABSTRACT

An asymptomatic full term pregnant lady with a grossly abnormal chest radiograph is presented as a clinical quiz. The diagnosis is discussed and the topic reviewed in detail.

Saudi Med J 2003; Vol. 24 (6): 677-679

Case Presentation

37-year-old Lebanese housewife who was 8 months A pregnant was admitted to the Gynecology Complex, Riyadh Department, Medical Rivadh, Kingdom of Saudi Arabia (KSA). She was para 2+0 and had uneventful previous and current pregnancies until the day of admission when she reported significant She had no other symptoms bleeding per vagina. referable to other systems and in particular had no Past medical history was respiratory symptoms. unremarkable except for laparoscopic cholecystectomy 2 years earlier that was uneventful. She attended the antenatal clinic in another facility and did not report any major event during the current pregnancy.

Examination revealed normal vital signs, and mild pallor. There was no clubbing or cyanosis. Examination of the chest was initially documented as being normal but later revealed minimal fine basal late inspiratory crepitations. Examination of the abdomen revealed a near full term gravid uterus. The other systems were normal on examination.

Initial investigations showed hemoglobin of 10.0 g/dL, normal urea, creatinine, electrolytes and liver

function tests. Ultrasound scan of the abdomen demonstrated placenta previa as the cause of ante partum hemorrhage. Patient was scheduled for lower segment cesarean section. At this stage she gave the history of a "long standing chest problem" which led to the request of a chest x-ray (Figure 1) and arterial blood gases (ABGs) prior to surgery. Arterial blood gases revealed PO₂ of 88.5 mm Hg, PCO₂ 30 mm Hg, pH 7.45, HCO₃- 27mmol/L and oxygen saturation of 98%. After delivery, pulmonary function tests (PFT) showed: forced expiratory volume in one second (FEV1) 3.6 L (90% predicted), forced vital capacity (FVC) 3.8 L, FEV1/FVC 94.7% and diffusion capacity for carbon monoxide (DLCO) was 82% predicted. She gave a family history, which lead to the diagnosis without further investigations.

Questions

- 1. What is the diagnosis?
- 2. What family history might she have given?

From the Department of Medicine, College of Medicine, King Khalid University Hospital, Riyadh, Kingdom of Saudi Arabia.

Received 20th January 2003. Accepted for publication in final form 25th March 2003.

Address correspondence and reprint request to: Dr. Abdullah A Abba, PO Box 50726, Riyadh 11533, *Kingdom of Saudi Arabia*. Tel. +966 56482435. Fax +966 (1) 4114590. E-mail: abbaiya@yahoo.com

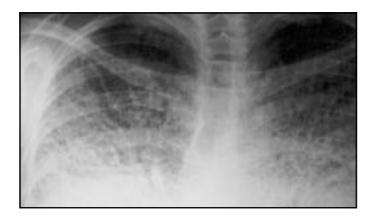

Figure 1 - Chest radiograph of patient.

Answers

1. The diagnosis is pulmonary alveolar microlithiasis (PAM). The chest radiograph (Figure 1) shows the classical widespread "sandstorm" micronodulation, which is predominant in the lower zones obscuring the heart borders and diaphragmatic outline. The patient, at full term pregnancy and inspite of the grossly abnormal chest radiograph, was asymptomatic. This is unique to PAM.

2. Patient gave a history of similar chest problem in 2 of her 3 brothers aged 39 and 41 years. One of the brothers had a lung biopsy for confirmation of the diagnosis. A positive family history is another clue to the diagnosis of PAM.

Discussion. Pulmonary alveolar microlithiasis is a rare condition of unknown etiology first described by Friedrich in 1856.¹ It is characterized by the deposition of calcispherytes in the alveoli. Over 300 cases have been reported in the international literature, a third of these from Turkey.² At least 8 cases have been reported from KSA.3-5 There are 2 recognized patterns of the disease: (i) a familial form accounting for 50% of cases in which there is female predominance. The mode of inheritance is believed to be autosomal recessive and (ii) a sporadic form in which there is equal sex distribution. Although this condition commonly presents between the third and fifth decades of life, it has been described in infants and an 80-year-old.6.7 The etiology is unknown and may be an inborn error of metabolism or inflammatory response to irritants or infections. A recent study by Castellana et al⁸ however confirms the autosomal recessive nature of the inheritance but does not support the role of other non-genetic factors in the pathogenesis of this condition.

The characteristic feature of this condition is the dissociation between clinical and radiological features, which are pathognomonic. Most patients remain asymptomatic until late in the disease. Mariotta et al⁹

described the largest case series of 48 patients in whom were asymptomatic. Where there were 35.4% symptoms, they include various grades of dyspnea (67.7%), cough (32.2%), chest pain (12.9%), fever (9.6%) and sputum with microliths (6.4%). Chronic cough may be the sole presentation.¹⁰ Examination may reveal minimal crackles (19%). In the advanced stage of the disease there may be cyanosis and signs of cor Patients may present with spontaneous pulmonale. pneumothorax. Diagnostic investigations include a chest radiograph, which shows widespread 'sandstorm' micro nodulation with basal predominance as in our case. There are reticular lines, which tend to obliterate the bronchovascular bundle, heart and diaphragm. Computerized tomography (CT) scan of the chest shows a calcified reticular pattern with thickening of the interlobular fissure and septa, sub pleural air cysts and paraseptal emphysema. These changes are usually basal and peripheral in distribution. Although said to be pathognomonic,¹¹ similar CT findings were described in pulmonary sarcoidosis.¹² Technetium-99m scan often shows diffuse uptake in both lungs. This type of diffuse uptake is also seen in patients in whom there are no radiological calcification but with hypercalcemia, and in patients on chronic hemodialysis. The mechanism in all cases being chemisorption on hydroxyapatite crystals.¹³ The presence or absence of diffuse uptake may depend on the stage and severity of the disease.¹⁴

Pulmonary function tests remain normal in most patients until late in the natural history of the disease as in our case in which the ABG was normal and the pulmonary function tests (PFTs) after delivery was In Mariotta et al⁹ series, 64.2% of cases had normal. normal PFTs, 28.7% restrictive and 7.1% obstructive patterns. Although the standard chest radiograph is confirmed characteristic, diagnosis is by the identification of microliths in the sputum or bronchoalveolar lavage (BAL) or on lung biopsy. The microliths are formed of calcium and phosphorous salts in the ratio of 2:1. Numerous other substances were found to be increased in the BAL fluid including ionizable iron and total protein.¹⁵ Microliths were not detected in the sputum of our patient and she declined procedures. Nevertheless, further invasive the confirmation of the diagnosis in her brother and the classical chest radiograph makes further invasive investigations unwarranted.

The lung is one of the internal organs most predisposed to soft tissue calcification. This can be either metastatic calcification, in which calcium is deposited in normal lung tissue or dystrophic wherein calcification is superimposed on previously injured lung. The former can further be sub-classified into benign or malignant causes. The most commonly causes of benign are chronic renal insufficiency metastatic on hemodialysis, orthotopic liver transplantation, primary hyperparathyroidism, milk-alkali syndrome and hypervitaminosis D. Common causes of malignant metastatic include parathyroid carcinoma, multiple

myeloma, breast carcinoma and choriocarcinoma. Dystrophic calcification is most common secondary to infections. These include tuberculosis, histoplasmosis, coccidioidomycosis, post varicella pneumonia, and paragonomiasis among others. Dystrophic calcification can also result from sarcoidosis, amyloidosis, and pulmonary vascular calcifications for example hemosidorosis; and inhalation of inorganic dusts such as silicosis and coal worker's pneumoconiosis. Pulmonary alveolar microlithiasis, however, is distinct from all these conditions. Apart from the classical radiological appearance as in Figure 1, it has a distinct histologic appearance. Unlike metastatic or dystrophic calcifications in which the calcification is in the interstitium or vascular compartments, in PAM lung laminated biopsy reveals multiple concentric calcispherytes within alveolar spaces measuring 250-750 um and variable degrees of fibrosis. Although in most patients the calcification is localized to the lungs, similar radiologic and pathologic findings were documented in the lumbar sympathetic chains and testes,¹⁶ kidneys^{17, 18} and seminal vesicles.¹⁹ These findings suggest PAM is a systemic disorder. When patients are symptomatic, treatment is usually supportive. Steroids have been tried but have not been found useful. Whole lung lavage, a highly successful means of treatment in pulmonary alveolar proteinosis, has not been found useful in PAM.²⁰ Anecdoctal reports of the use of disodium etidronate, an agent that inhibits the microcyrstal growth of hydroxyapatite, have given mixed results.^{20,21} Nasal continuous positive airway pressure, by decreasing the physiologic intrapulmonary shunt may help alleviate symptoms in advanced cases.²² Bilateral sequential lung transplant is a viable option for advanced cases.²³ The natural history of the disease is a very slow progression to cor pulmonale and death. This may range from as short as 5 years to as long as 41 years.²⁴

Acknowledgment. The author would like to thank Dr. Abdullah Al-Mobeireek for reviewing the manuscript.

References

- 1. Barnard NJ, Crocher PR, Blainey AD, Davier RJ, Ell SR, Levison DA. Pulmonary alveolar microlithiasis. A new analytical approach. *Histopathology* 1987; 11: 639-645.
- 2. Ucan ES, Keyf AI, Aydilek R, Yalcin Z, Sebit S, Kudu M et al. Pulmonary alveolar microlithiasis: a review of Turkish reports. *Thorax* 1993; 48: 171-173.
- Biary MS, Abdullah MA, Assaf HM, Wazzan A. Pulmonary alveolar microlithiasis in a Saudi child and two cousins. *Ann Trop Paediatr* 1993; 13: 409-413.
- Nouh MS. Pulmonary alveolar microlithiasis: a report on four cases. *East Afr Med J* 1991; 68: 39-42.

- Hawass ND, Noah MS. Pulmonary alveolar microlithiasis. *Eur J Respir Dis* 1986; 69: 199-203.
- 6. Caffrey PR, Altman RS. Pulmonary alveolar microlithiasis: occurring in premature twins. *J Pediatr* 1965; 66: 758-760.
- Sears MR, Chang AR, Taylor AJ. Pulmonary alveolar microlithiasis. *Thorax* 1971; 26: 704-711.
- Castellana G, Gentile M, Castellana R, Fiorente P, Lamorgese V. Pulmonary alveolar microlithiasis: Clinical features, evolution of the phenotype and review of literature. *Am J Med Gen* 2002; 3: 220-224.
- Mariotta A, Guidi L, Papale M, Ricci A, Bisetti A. Pulmonary alveolar microlithiasis: review of Italian reports. *Eur J Epidemiol* 1997; 13: 587-590.
- Turktas I, Saribas S, Balkanci F. Pulmonary alveolar microlithiasis presenting as chronic cough. *Postgrad Med J* 1993; 69: 70-71.
- Chang YC, Yang PC, Luh KT, Tsang YM, Su CT. High resolution computerized tomography of pulmonary alveolar microlithiasis. *J Formos Med Assoc* 1999; 98: 440-443.
- Weinstein DS. Pulmonary sarcoidosis: calcified micronodular pattern simulating pulmonary alveolar microlithiasis. *J Thorac Imaging* 1999; 14: 218-220.
- Coolens JL, Devos P, De Roo M. Diffuse pulmonary uptake of 99m Tc bone-imaging agents: case report and survey. *Eur J Nucl Med* 1985; 11: 36-42.
- Erelel M, Kiyan E, Cuhadaroglu C, Yilmazbayhan D, Kilicaslan Z. Pulmonary alveolar lithiasis in two siblings. *Respiration* 2001; 68: 327-330.
- Pracyk JB, Simonson SG, Young SL, Ghio AJ, Roggli VL, Piantadosi CA. Composition of lung lavage in pulmonary alveolar microlithiasis. *Respiration* 1996; 63: 254-260.
- Coetzee T. Pulmonary alveolar microlithiasis with involvement of the sympathetic nervous system and gonads. *Thorax* 1970; 25: 637-642.
- Kruger S, Brandenburg VM, Hoffmann R, Breuer C, Riehl J. Pulmonary alveolar microlithiasis – a rare cause of bilateral extensive pulmonary infiltrates. *Med Klin* 2002; 97: 304-307.
- Pant K, Shah A, Mathur RK, Chhabra SK, Jain SK. Pulmonary alveolar microlithiasis with pleural calcification and nephrolithiasis. *Chest* 1990; 98: 245-246.
- Arslan A, Yalin T, Akan H, Belet U. Pulmonary alveolar microlithiasis associated with calcification in seminal vesicles. J Belge Radiol 1996; 79: 118-119.
- 20. Mariotta S, Guidi L, Mattia P, Torrelli L, Pallone G, Pedicelli G et al. Pulmonary alveolar microlithiasis: a report of two cases. *Respiration* 1997; 64: 165-169.
- Jankovic S, Pavlov N, Ivkosic A, Erceg I, Glavina-Durdov M, Tocil J, et al. Pulmonary alveolar microlithiasis in childhood: clinical and radiological follow-up. *Pediatric Pulmonol* 2002; 34: 384-387.
- 22. Freiberg DB, Young IH, Laks L, Regnis JA, Lehrhaft B, Sullivan CE. Improvement in gas exchange with nasal continuous positive airway pressure in pulmonary alveolar microlithiasis. *Am Rev Respir Dis* 1992; 145: 1215-1216.
- Edelman JD, Bavaria J, Kaiser LR, Litzky LA, Pavevsky HI, Kotloff RM. Bilateral sequential lung transplantation for pulmonary alveolar microlithiasis. *Chest* 1997; 112: 1140-1144.
- Moran CA, Hochholzer L, Haleton PS, Johnson FB, Koss MN. Pulmonary alveolar microlithiasis: a clinicopathologic and chemical analysis of seven cases. *Arch Pathol Lab Med* 1997; 121: 607-611.