# Yield and complications of flexible fiberoptic bronchoscopy in a teaching hospital

Abdulaziz H. Alzeer, FRCP (C), Hadil A. Al-Otair, MRCP(UK), Mohammed S. Al-Hajjaj, FRCP (C).

## ABSTRACT

**الهدف**: تقييم مدى فعالية تنظير القصبات بالمنظار القصبي الليفي المرن في تشخيص الحالات المرضية وتقييم الاختلاطات الناجمة عن هذا الفحص في مستشفى الملك خالد الجامعي ( مستشفى كبير في الرياض \_ المملكة العربية السعودية ).

**الطريقة**: مراجعة لتقارير تنظير القصبات مع ما يوافقها من نتائج المرضى الذين خضعوا للتنظير خلال ثلاث سنوات من كانون الثاني ( يناير ) ٢٠٠٤م وحتى كانون أول ( ديسمبر ) ٢٠٠٦م, حيث تتظمن هذه المراجعة أستطبابات التنظير, التشخيصي المحتمل , التشخيصي النهائي و الاختلاطات التي سجلت أثناء وبعد التنظير.

النتائج: تم إجراء الدراسة على ٧٠٧ مريض. ٥٩٢ ( ٨٣,٧) خضعواً لتنظير القصبات بهدف تشخيصي , ١١٥ (١٦,٣٪) خضعوا لتنظير القصبات بهدف علاجي , متوسط العمر ٤٢ -- ١٨ عام, الخمج ( الأنتان ) بالتفطرات السلية ( الدرن ) والسرطان كانا أهم الاستطبابات لإجراء التنظير ( ٩ ر٣٥٪ و ٩ ر٢٥٪ ) بالترتيب والنتيجة الإجمالية لقدرة التشخيصي كانت ٥٨٪. تم تأكيد تشخيصي التدرن ( السل ) في ٦٧٪ من الحالات المشتبهة بها , ذات الرئة الجرثومية تأكيد تشخّيصي ٥ . ٢٠ ٪ , وتم تأكيد الأورام السرطانية في ٢٦٦٢٪ من الحالات المشتبه بها باستخدام إجراءات تنظيرية مختلفة . وتم تشخيص ٣٧ (٤٣٪) مريض من أصل ٨٦ مريض مصاب بأمراض الرئة الخلالية , حيث تم تشخيص الداء الفرناوى ( الساركويتد ) بنسبة ٥٧٪ أو ذات الرئة الخلالية العادية بنسبة ٤٠٪ بينما تم تأكيد مرض ( Boop ) بنسبة ٨٨٪ والنسبة الإجمالية للاختلاطات كانت ٥٪ حيث لوحظ حدوث تراوح الصدر بنُسبة ٥٦, ١٠٪ وكان حدوثه بشكل خاص فقط مع أخذ الخزعة عبر القصبات , معدل الوفيات كان صفر بالمئه .

**خاتمة**: يعتبر استخدام المنظار القصبي الليفي المرن لتنظير القصبات وسيلة تشخصيه ناجحة , وبنسبة اختلاطات منخفضة القدرة لتشخيصه في مركزنا كانت مماثلة لتلك في المراكز الغربية.

**Objective:** To assess the diagnostic yield and safety of flexible fiberoptic bronchoscopy (FFB).

**Methods:** A retrospective review of bronchoscopy reports and corresponding patients' charts over 3 years from January 2004 - December 2006 in King Khalid University Hospital, Riyadh, Kingdom of Saudi Arabia. Indication for procedure, suspected diagnosis, final diagnosis, and complications were reported.

Results: Out of 720 patients, 707 (98.2%) patients had a full follow up. Five hundred and ninety-two (83.7%) underwent FFB for diagnostic purposes and 115 (16.3%) for therapeutic purposes. The mean age was  $42 \pm 18$  years. Infection, including mycobacterium tuberculosis, and malignancy were the 2 main indications for FFB (35.9% and 25.9%). The overall diagnostic yield was 58%. Tuberculosis was diagnosed in 67% of suspected cases, whereas bacterial pneumonia was diagnosed in 40.5%. Malignancy was confirmed in 61.2% of suspected cases. Bronchoscopy diagnosed 37 (43%) of 86 patients with interstitial lung disease. The diagnostic yield was 57% for sarcoidosis, 40% for usual interstitial pneumonia and 88% for bronchiolitis obliterans organizing pneumonia. The overall complication rate was 5%; pneumothorax occurred in 0.56% and was associated exclusively with transbronchial biopsy. No mortality was observed.

**Conclusion:** Flexible fiberoptic bronchoscopy is a useful diagnostic tool with a low rate of complications. The diagnostic yield in our institution is similar to that reported in Western series.

#### Saudi Med J 2008; Vol. 29 (1): 55-59

From the Pulmonary Division, Department of Medicine, King Khalid University Hospital, Riyadh, Kingdom of Saudi Arabia.

Received 22nd April 2007. Accepted 12th August 2007.

Address correspondence and reprint request to: Dr. Abdulaziz H. Alzeer, Associate Professor, Department of Medicine (38), King Khalid University Hospital, PO Box 18321, Riyadh 11415, Kingdom of Saudi Arabia. Tel. +966 (1) 4672698. E-mail: alzeerahm@yahoo.com

Ilexible fiberoptic bronchoscopy (FFB) is a well  $\Gamma$  established procedure in pulmonary medicine. It is considered an important tool in the diagnosis, staging, and the therapy of lung cancer and many other varieties of pulmonary diseases.<sup>1-3</sup> Its safety and diagnostic yield have been reported before.<sup>2-4</sup> Complications are well known but rare.<sup>4,5</sup> Several medical centers all over the world have discussed their experience using this technique. Their diagnostic yield varied due to differences in techniques, patient's recruitment, and local laboratory experience.<sup>6-9</sup> In the Middle East however, there have been few reports of using bronchoscopy as a diagnostic procedure.<sup>10,11</sup> These reports are either descriptive or had a relatively small number of patients. Therefore, we decided to assess the diagnostic yield of routine bronchoscopy in patients with different pulmonary diseases in a large university hospital in Riyadh, Saudi Arabia.

Methods. All consecutive FFB were retrospectively reviewed using bronchoscopy reports and corresponding patient's charts over 3 years from January 2004 -December 2006 in King Khalid University Hospital, Riyadh, Saudi Arabia. The study was approved by the hospital's ethical committee and consent was obtained from each patient prior to procedure. Each FFB was completed by a pulmonary physician or a fellow under a consultant's supervision. Demographic data were recorded including: age, gender, indication for procedure, pre-medication, radiographic findings, suspected diagnosis, bronchoscopy findings, final diagnosis, and complications of bronchoscopy. Suspected diagnosis was based on clinical and radiographic findings whereas final diagnosis was based on microbiological and histopathological diagnosis. The procedure was performed using a fiberoptic bronchoscopy (Olympus BF type 1 T260) in an equipped endoscopy suite. In the case of unstable or intubated patients, the procedure was performed in the intensive care unit (ICU). Premedication consisted of administration of inhaled and liquid xylocaine to the oropharynx and nostrils. Midazolam and other pre-medications were left to the discretion of the pulmonary physician. All patients were supplemented with oxygen through nasal cannula and were continuously monitored with electro-cardiogram and pulse oximetry. Bronchoscopy was performed in supine position. Liquid xylocaine 2% was administered through the bronchoscope directly to the vocal cords and the bronchial tree as needed. Bronchial brushing, bronchoalveolar lavage (BAL), bronchial biopsy (BB) were performed as per international recommendations.<sup>12</sup> Transbronchial biopsy (TBB) was performed blindly.

*Statistical analysis.* Data collected were encoded into MS Excel 2003 for windows XP professional. Age was presented as mean ± standard deviation. Due to

56 Saudi Med J 2008; Vol. 29 (1) www.smj.org.sa

the descriptive nature of this study, all other data were presented as percentages (%).

Results. A total of 720 patients underwent FFB procedures. Thirteen patients (1.8%) were excluded due to incomplete follow up data. The remaining 707 patients were studied. Their mean age was  $42 \pm 18$  years and 452 (63.9%) were males. Of 707 bronchoscopies, 592 (83.7%) were diagnostic and 115 (16.3%) were therapeutic. A total of 540 BAL, 267 cytobrushing, 129 TBB, and 78 BB were performed. Indications for bronchoscopy are shown in Table 1. The overall diagnostic yield was 344 (58%). Infection including TB was suspected in 35.9%, followed by malignancy in 25.9%. Active TB was suspected in 91 (35.8%) while 163 (64.2%) had unresolved pneumonia (Figure 1). Bacterial pneumonia was diagnosed microbiologically in 66 (40.5%), pneumocystis carinii pneumonia in 3 (1.8%) and Candida species in 10 (6.1%). In 10 (4.9%) patients alternative diagnosis was confirmed, mainly TB and 2 patients had bronchiolitis obliterans organizing pneumonia (BOOP). In the remaining 74 (45.4%) samples no organisms were isolated. Overall, FFB was diagnostic of pulmonary TB in 61 (67%) patients. Bronchoalveolar lavage of 23 (37.7%) samples with 3 smear-negative sputum where positive with AFB stain whereas, BAL culture was positive in 50 (54.9%) samples. Transbronchial biopsy revealed granuloma in 11 (9.9%). Tuberculosis was excluded in 30 patients, out of which 19 patients were treated for pneumonia. Of 183 patients, suspected to have malignancy, 112 (61.2%) patients were confirmed using various bronchoscopic procedures, BB were positive in 68 (37.2%), cytobrushing in 53 (29%), and BAL in 56 (30.6%). Surgical biopsy proved malignancy

**Table 1** - Indications of bronchoscopy of all patients (n=707).

No. of patients (%)	
254	(35.9)
91	(35.8)
163	(64.2)
183	(25.9)
86	(12.2)
69	(9.8)
102	(14.4)
3	(0.4)
10	(1.4)
	254 91 163 183 86 69 102 3

Yield and complications of flexible fiberoptic bronchoscopy ... Alzeer et al

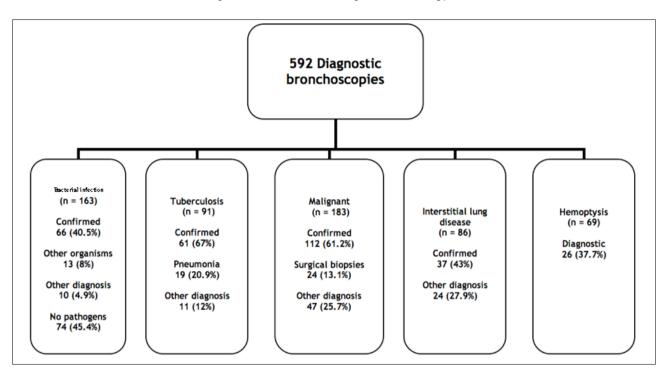

Figure 1 - Diagnostic yield of flexible fiberoptic bronchoscopy in 592 patients.

**Table 2** - Percentage of complications of bronchoscopy (n=707).

Complications	No. of patients (%)	
Hypoxia	14	(2.0)
Minor bleeding	10	(1.4)
Pneumothorax	4	(0.6)
Bronchospasm	3	(0.4)
Massive bleeding	2	(0.3)
Bradycardia	2	(0.3)
Total	35	(5.0)

in 24 (13.1%) patients. The remaining 47 (25.7%) patients alternative diagnosis was confirmed; mainly bronchiectasis, infection, and interstitial fibrosis. Endobronchial malignancies were diagnosed in 65 patients (94.2%) out of 69 who had a macroscopically visible tumor. Interstitial lung disease was confirmed in 37 (43%) patients with TBB. Out of 21 patients with sarcoidosis, 12 (57%) were diagnosed by TBB and endobronchial biopsy. The other 6 patients were diagnosed on the basis of CT scan of the lung and/or skin and liver biopsy, and the remaining 3 patients by open lung biopsies. In 20 UIP patients, 8 were diagnosed (40%) by TBB, 6 patients by CT scan, and 6 patients underwent open lung biopsy. Out of 4 patients with non specific interstitial pneumonitis, 2 were

diagnosed by TBB. Bronchiolitis obliterans organizing pneumonia was diagnosed in 8 out of 9 patients by TBB. The rest of TBB revealed extrinsic allergic alveolitis in 2, eosinophilic pneumonia in 4 and radiation pneumonitis in one. Only 26 (37.7%) patients with hemoptysis were confirmed to have existing pathology, 5 with malignancy, 10 with pneumonia, 7 with chronic bronchitis and 4 due to post nasal discharge (one of them had allergic rhinitis and 3 had nasal polyps). Complications are shown in Table 2.

**Discussion.** The study confirms the importance of FFB in the diagnosis of different pulmonary diseases. Our main finding is that, the yield from bronchoscopy in our institution is in keeping with recent published data from other parts of the world.<sup>6-9</sup> Although the indication for bronchoscopy remained the same, different regions may have different priorities. Our findings are in agreement with recent reports from neighboring countries where infection was the most common indication for bronchoscopy, and was confirmed in 31-51% of cases.<sup>9,10</sup> Reports from other Asian countries such as Malaysia and Ceylon confirmed that infection was the most common diagnosis made by bronchoscopy<sup>13,14</sup> contrary to reports from Western countries, where infections ranked second after malignancy.<sup>7,8</sup> The utility of FFB in the diagnosis of pulmonary TB is well established. Previous reports from different countries obtained a yield of 7.5-27% of

BAL in smear-negative sputum.<sup>15-18</sup> Our results are in agreement with these reports, with overall diagnostic yield of 67%. However, our results are less than the study carried out by Anderson et al,<sup>19</sup> where 19/20 (95%) had a positive culture of BAL. The discrepancy we thought was due to their performance of bronchoscopy after one single smear negative sputum sample, whereas in our study, there were 3 negative sputum samples obtained before bronchoscopy. Recently, Al-Zahrani et al<sup>20</sup> showed that multiple tests improved the diagnostic yield of induced sputum testing. We believe our results reflect the practice of our institution and are in keeping with previous major reports.<sup>16,21</sup> In the present study, 163 bronchoscopies were performed due to pneumonia, and 87 bronchoscopies performed in ICU. Recent studies by Jain et al<sup>22</sup> and Von Eiff et al<sup>23</sup> had shown usefulness of FFB in immunocompromised patients and they had a yield of 53-59%. The rates of positive finding in our study were 48.5% and for immunocompromised patients were 38%, which is lower than those of Jain et al.<sup>22</sup> Many of our patients had received antibiotics before bronchoscopy. This could have reduced our diagnostic yield of pneumonia.<sup>24</sup> Flexible fiberoptic bronchoscopy is the procedure of choice in the diagnosis of bronchial malignancies. In our series, the diagnostic yield was 61.2% and for macroscopically visible malignancy, the diagnostic yield was 94.2%. These results were in agreement with the recent published review articles<sup>22</sup> which tested the performance characteristics of various modalities for diagnosis of suspected lung cancer and has showed a 74% sensitivity of FFB in endoscopically visible tumor, followed by cytobrushing 59%, washing 48%, and combined modalities was 88%.<sup>22</sup> The overall diagnostic yield for malignancy in our study is lower than that reported in western countries.<sup>25</sup> This can be explained by the low yield of satisfactory aspirates from peripherally located tumors, and the low positive confirmation from suspected malignancy cases due to a number of false-negative results.<sup>26,27</sup> Transbronchial biopsy is important in the diagnosis of interstitial lung disease. It can exclude diseases such as sarcoidosis, lymphangitic carcinomatosis, and infection. In this study, sarcoidosis was diagnosed in 57% of cases and UIP was confirmed in 40%. Our results confer with a recent report by Berbescu et al, who confirmed the pathological changes of UIP on TBB in 9 of 22 patients with interstitial lung disease and concluded that TBB may be more useful in confirming UIP than was previously recognized.<sup>28</sup> The risk inherent in the bronchoscopy examination itself appears slight. It can virtually be eliminated by careful screening and proper preparation of the patients and skillful bronchoscopic technique.<sup>29</sup> The mortality in our study was nil and the complication rate was 5%. Previous studies gave a mortality rate ranging between 0.01% and 5%.29 Our rate of major complications is more favorable than previous reports.<sup>10</sup> This can be related to better patient selection, highly experienced bronchoscopists and to close adherence to ATS recommendations in performing TBB and BB.<sup>29</sup> Pneumothorax occurred in 0.56% which was associated exclusively with TBB. The low rate of pneumothorax in our study supports the recent publication which concluded that TBB without fluoroscopy is a safe procedure particularly in sarcoidosis and diffuse neoplasm.<sup>30</sup> Previous reports had shown that the rate of pneumothorax varied between 0.08 and 5%.<sup>31</sup>

The retrospective nature of this study caused its limitations such as data may be biased by selection. Furthermore, future studies may concentrate on the new diagnostic and therapeutic bronchoscopic interventions. In summary, this study confirmed that, FFB is a safe and useful diagnostic tool. The yield of our study is similar to that of Western series and in concordance with the recent reports from this region that infection remains the leading indication for FFB.

### References

- Gasparini S. Bronchoscopic biopsy techniques in the diagnosis and staging of lung cancer. *Monaldi Arch Chest Dis* 1997; 52: 392-398.
- Elston WJ, Whittaker AJ, Khan LN, Flood-Page P, Ramsay C, Jeffery PK, Barnes NC. Safety of research bronchoscopy, biopsy and bronchoalveolar lavage in asthma. *Eur Respir J* 2004; 24: 375-377.
- 3. Ouellette DR. The safety of bronchoscopy in a pulmonary fellowship program. *Chest* 2006; 130: 1185-1190.
- Trouillet JL, Guiguet M, Gibert C, Fagon JY, Dreyfuss D, Blanchet F, Chastre J. Fiberoptic bronchoscopy in ventilated patients. Evaluation of cardiopulmonary risk under midazolam sedation. *Chest* 1990; 97: 927-933.
- Colt HG, Prakesh UBS, Offord KP. Bronchoscopy in North America: survey by the American Association for Bronchology, 1999. *Journal of Bronchology* 2000; 7: 8-25.
- 6. Ortqvist A, Kalin M, Lejdeborn L, Lundberg B. Diagnostic fiberoptic bronchoscopy and protected brush culture in patients with community-acquired pneumonia. *Chest* 1990; 97: 576-582.
- Dreisin RB, Albert RK, Talley PA, Kryger MH, Scoggin CH, Zwillich CW. Flexible fiberoptic bronchoscopy in the teaching hospital. Yield and complications. *Chest* 1978; 74: 144-149.
- 8. Honeybourne D. Survey of flexible fiberoptic bronchoscopy in UK. *Eur Respir J* 2002; 20: 789.
- 9. Mak VH, Johnston ID, Hetzel MR, Grubb C. Value of washings and brushings at fiberoptic bronchoscopy in the diagnosis of lung cancer. *Thorax* 1990; 45: 373-6.
- Alamoudi OS, Attar SM, Ghabrah TM, Kassimi MA. Bronchoscopy, indications, safety and complications. Saudi Med J 2000; 21: 1043-1047.
- Sawy MS, Jayakrishnan B, Behbehani N, Abal AT, El-Shamy A, Nair MG. Flexible fiberoptic bronchoscopy. Diagnostic yield. *Saudi Med J* 2004; 25: 1459-1463.
- 12. British Thoracic Society Bronchoscopy Guidelines Committee, a Subcommittee of Standards of Care Committee of British Thoracic Society. British Thoracic Society guidelines on diagnostic flexible bronchoscopy. *Thorax* 2001; 56 Suppl 1: i1-i21.

- Yaacob I, Harun Z, Ahmad Z. Fibreoptic bronchoscopy--a Malaysian experience. *Singapore Med J* 1991; 32: 26-28.
- 14. Jayasundera C. Experience with flexible fibreoptic bronchoscopy. Ceylon Med J 1996; 41: 131-134.
- Liam CK, Chen YC, Yap SF, Srinivas P, Poi PJ. Detection of Mycobacterium tuberculosis in bronchoalveolar lavage from patients with sputum smear-negative pulmonary tuberculosis using a polymerase chain reaction assay. *Respirology* 1998; 3: 125-129.
- Charoenratanakul S, Dejsomritrutai W, Chaiprasert A. Diagnostic role of fiberoptic bronchoscopy in suspected smear negative pulmonary tuberculosis. *Respir Med* 1995; 89: 621-623.
- Wong CF, Yew WW, Chan CY, Au LY, Cheung SW, Cheng AF. Rapid diagnosis of smear-negative pulmonary tuberculosis via fibreoptic bronchoscopy: utility of polymerase chain reaction in bronchial aspirates as an adjunct to transbronchial biopsies. *Respir Med* 1998; 92: 815-819.
- Tueller C, Chhajed PN, Buitrago-Tellez C, Frei R, Frey M, Tamm M. Value of smear and PCR in bronchoalveolar lavage fluid in culture positive pulmonary tuberculosis. *Eur Respir J* 2005; 26: 767-772.
- Anderson C, Inhaber N, Menzies D. Comparison of sputum induction with fiber-optic bronchoscopy in the diagnosis of tuberculosis. *Am J Respir Crit Care Med* 1995; 152 (5 Pt 1): 1570-1574.
- Al-Zahrani K, Al Jahdali H, Poirier L, René P, Menzies D. Yield of smear, culture and amplification tests from repeated sputum induction for the diagnosis of pulmonary tuberculosis. *Int J Tuberc Lung Dis* 2001; 5: 855-860.
- 21. Conde MB, Soares SL, Mello FC, Rezende VM, Almeida LL, Reingold AL, et al. Comparison of sputum induction with fiberoptic bronchoscopy in the diagnosis of tuberculosis: experience at an acquired immune deficiency syndrome reference center in Rio de Janeiro, Brazil. Am J Respir Crit Care Med 2000; 162: 2238-2240.

- 22. Jain P, Sandur S, Meli Y, Arroliga AC, Stoller JK, Mehta AC. Role of flexible bronchoscopy in immunocompromised patients with lung infiltrates. *Chest* 2004; 125: 712-722.
- von Eiff M, Zühlsdorf M, Roos N, Thomas M, Büchner T, van de Loo J. Pulmonary infiltrates in patients with haematologic malignancies: clinical usefulness of non-invasive bronchoscopic procedures. *Eur J Haematol* 1995; 54: 157-162.
- Weyers CM, Leeper KV. Nonresolving pneumonia. *Clin Chest Med* 2005; 26: 143-158.
- Schreiber G, McCrory DC. Performance characteristics of different modalities for diagnosis of suspected lung cancer: summary of published evidence. *Chest* 2003; 123 (1 Suppl): 115S-128S.
- Baaklini WA, Reinoso MA, Gorin AB, Sharafkaneh A, Manian P. Diagnostic yield of fiberoptic bronchoscopy in evaluating solitary pulmonary nodules. *Chest* 2000; 117: 1049-1054.
- 27. Chhajed PN, Bernasconi M, Gambazzi F, Bubendorf L, Rasch H, Kneifel S, et al. Combining bronchoscopy and positron emission tomography for the diagnosis of the small pulmonary nodule < or = 3 cm. *Chest* 2005; 128: 3558-3564.
- Berbescu EA, Katzenstein AL, Snow JL, Zisman DA. Transbronchial biopsy in usual interstitial pneumonia. *Chest* 2006; 129: 1126-1131.
- Bolliger CT, Mathur PN, Beamis JF, Becker HD, Cavaliere S, Colt H, et al. ERS/ATS statement on interventional pulmonology. European Respiratory Society/American Thoracic Society. *Eur Respir J* 2002; 19: 356-573.
- Anders GT, Johnson JE, Bush BA, Matthews JI. Transbronchial biopsy without fluoroscopy. A seven-year perspective. *Chest* 1988; 94: 557-560.
- 31. Pue CA, Pacht ER. Complications of fiberoptic bronchoscopy at a university hospital. *Chest* 1995; 107: 430-432.

# **Case Reports**

Case reports will only be considered for unusual topics that add something new to the literature. All Case Reports should include at least one figure. Written informed consent for publication must accompany any photograph in which the subject can be identified. Figures should be submitted with a 300 dpi resolution when submitting electronically or printed on high-contrast glossy paper when submitting print copies. The abstract should be unstructured, and the introductory section should always include the objective and reason why the author is presenting this particular case. References should be up to date, preferably not exceeding 15.