An unusual case of bezoar from Sudan

Nada H. Abdel-Rahman, MBBS, MD, Awad M. Ahmed, MBBS, MD.

ABSTRACT

أن أكل المواد عادة غذائية غير طبيعية حيث يأكل المرضى مواد غير غذائية بشكل مستمر والتي تؤدي إلى عواقب صحية. نستعرض في هذا التقرير مريض شخص لعدة أشهر بآلام الظهر وإمساك بدون استفراغ وألم المعدة أو الانتفاخ. كما كان يعاني من عزلة اجتماعية وانفعال الشخصية أكثر من 5 أعوام. تم التأكد من التشخيص بعد نتائج الأشعة وظهر عدة أجسام غريبة مظلمة. هنالك عدة أنواع لأكلُّ المواد الغريبة صنفت طبقاً للمادة المتناولة. ونتيجة لذلك، قد تظهر كتلة عالقة في الجهاز الهضمي نتيجة ابتلاعها. وتعد المواد الحصوية الصلبة في المعدة من الأنواع النادرة للكتل العالقة في الجهاز الهضمي. كما أن العلامات المهمة لتشخيص الكتل العالقة في الجهاز الهضمي هي إمساك حاد، وآلام بطن وظهر متكررة وآلام التبرز. قد يتأخر التشخيص لسنوات خاصة أنها غير مرتبطة بالتاريخ المرضى، وفحص البطن، أو نتائج الأشعة.

Pica is an abnormal eating behavior in which patients persistently eat non-food materials, which can lead to health consequences. A man presented complaining of several months of back pain and constipation without vomiting, abdominal pain, or distension. He experienced increasing social isolation and emotional lability over 5 years. Radiological findings confirmed the diagnosis, noting multiple radiopaque foreign bodies. Several types of pica are described based on the substance consumed. Bezoars may develop in the gastrointestinal tract as a result of these ingestions. Lithobezoars are rare types of bezoars, more common in males and psychiatric patients. An important clue to the diagnosis of lithobezoars is severe constipation, recurrent abdominal or back pain, and painful defecation. The diagnosis might not be made for years if such symptoms are not related to careful history, abdominal examination, or radiological findings.

Saudi Med J 2014; Vol. 35 (2): 189-191

From the Department of Internal Medicine, Faculty of Medicine, University of Bahri, Bahri, Sudan.

Received 26th September 2013. Accepted 2nd January 2014.

Address correspondence and reprint request to: Dr. Nada H. Abdel-Rahman, Omdurman A&E Hospital, PO Box 128, Omdurman Town, Khartoum, Sudan. Tel. +249 12290488. E-mail: nada_a_rahman@hotmail.com

Pica is defined according to ICD-10 classification as an abnormal eating behavior in which patients persistently eat non-food materials or crave abnormal foodstuffs. It was an ancient habit recognized by Hippocrates in the 4th century BC. A number of health risks are related to pica including intestinal obstruction, iron deficiency, poisoning, parasitic infestations, and dental related abnormalities. 1-5 Pica is usually diagnosed when a patient presents with such complications. Presentation may be nonspecific and without a thorough history, diagnosis may be missed. Morbidity resulting from chronic pain may be limited by maintaining an astute clinical suspicion for pica and bezoars in a patient presenting with nonspecific, ongoing back, or abdominal pain. We could not source similar reports from Sudan after performing a literature search of the Cochrane Library and PubMed databases. Our objective in presenting this case is to highlight the diagnostic challenges of bezoar, which can be elicited by performing comprehensive clinical history and examination.

Case Report. A 36-year-old African man presented to an academic emergency center in Sudan with a history of several months of back pain and constipation. This was not associated with vomiting or abdominal distension. There was no history of rectal bleeding. He denied any loss of weight or appetite. Vital signs were within normal limits. His abdomen was neither tender nor distended. Bowel sounds were normal and rectal examination revealed a full rectum with small pellet-like fecal matter. Notably, his smiling demeanor was inconsistent with his reported degree of pain. Blood investigation results, including his complete blood count, were unremarkable. The plain abdominal x-ray showed numerous opaque stones of different sizes scattered within the rectosigmoid and descending colon (Figures 1 & 2). This finding was an important clue in diagnosing the patient.

Further history revealed the tendency and craving of the patient to different types of non-food substances such as asphalt stones, pebbles, sack cloth, and Guena, a woody roofing material. This habit started 5 years prior to presentation, and he had become socially isolated with emotional lability since then. He was treated with lactulose laxative and paraffin oil. One week later, the symptoms resolved and he was pain-free. Post evacuation plain x-ray did not reveal any residual stones in the colon (Figure 3). A psychiatric assessment

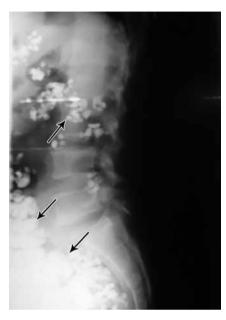

Figure 1 - Lateral view of the spine showing multiple radio-opaque filling defects in the rectum, sigmoid, and descending colon.

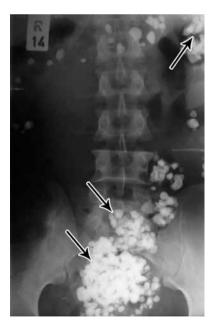

Figure 2 - A plain abdomen x-ray showing multiple radio-opaque filling defects in the rectosigmoid, descending colon, and part of transverse colon.

was arranged with the liaison of a psychological counsellor. A definite diagnosis of an anxiety disorder (obsessive compulsive disorder) was made. Treatment of his underlying psychiatric illness would reduce the recurrence of his abnormal eating habits.

A formal consent was taken from the patient and the author declares no conflict of interest.

Discussion. Different types of pica are described in the literature, including geophagia (eating earthy substances such as clay or chalk), chthonophagia (eating dirt), amylophagia (eating uncooked starch), lithophagia (eating stone, or gravel), and ingestion of other substances such as paper, glass, and ceramics.^{6,7} Bezoars are foreign bodies or materials found in the gastrointestinal tract that generally increase in size by accretion of food or fibers. Bezoars, most often are found in the stomach as persistent concretions of plants (phytobezoar), persimmons (diospyrobezoars), and hair (trichobezoar). Bezoars may arise from ingestion of the suspected substances for a long time or in large quantities. Bezoars may cause intestinal obstruction and severe constipation by occluding the lumen of the colon, especially at the rectosigmoid level.^{8,9}

Lithobezoars are rare types of bezoars, and we were only able to find very few reported cases on literature review.³⁻⁹ Lithobezoars are more common in males and usually found among psychiatric patients.⁴ The "colonic

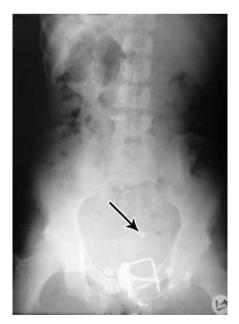

Figure 3 - A plain abdomen x-ray of the same patient, one week after treatment showing just a few radio-opaque filling defects in the rectosigmoid colon.

crunch sign," which is the prickly fecal mass sensation felt during per rectal examination, is characteristic of lithobezoars. ¹⁰ An important clue to the diagnosis of lithobezoars is severe constipation, recurrent abdominal or back pain, and painful defecation. The diagnosis might not be made for years if such symptoms are not related to careful history, abdominal examination, or radiological findings. A plain x-ray of the abdomen with scattered radio-opaque shadows named as "corn on the cob" is pathognomonic for lithobezoars. ⁹ Underlying psychiatric disorders and mental illness associated with lithobezoars should be evaluated and corrected.

The type and cause of pica will determine the treatment modalities for each case. A nutritional deficiency can be corrected by supplementation of the insufficient items (for example, iron-containing vitamins). Such repletion may quench the urges and cravings in some iron-deficient patients. Psychological consultations are appropriate for some patients and play an important role in treatment for many patients with pica. Constipation should be treated with a regimen of stool softeners and laxatives as appropriate.

In conclusion, pica resulting in lithobezoars should be suspected in patients with abnormal behavior presenting to the emergency center with constipation and severe back pain. Careful history including ingestions and psychiatric symptoms should be elicited as well as the completion of a full abdominal and rectal exam. Radiographs confirm the diagnosis. **Acknowledgment.** We would like to thank Dr. Elizabeth Fihe, for her assistance in revising the manuscript. Thanks also to Dr. Abdelaziz Abu Doraa for reviewing the figures for clarity and correctness.

References

- Senol M, Ozdemir ZÜ, Sahiner IT, Ozdemir H. Intestinal Obstruction due to Colonic Lithobezoar: A Case Report and a Review of the Literature. Case Rep Pediatr 2013; 2013: 854975.
- Oner N, Kaya Z, Turkyilmaz Z, Karabulut R. An Unusual Cause of Iron Deficiency Anaemia in a Child with Colonic Lithobezoar: Case Report and Review of the Literature. *Journal* of *Hematology* 2012; 1: 28-31.
- Sabouraud S, Testud F, Descotes J, Benevent M, Soglu G. Lead poisoning following ingestion of pieces of lead roofing plates: pica-like behavior in an adult. *Clin Toxicol (Phila)* 2008; 46: 267-269.
- Robinson BA, Tolan W, Golding-Beecher O. Childhood pica. Some aspects of the clinical profile in Manchester, Jamaica. West Indian Med J 1990; 39: 20-26.
- Aparna PV, Austin RD, Mathew P. PICA. *Indian J Dent Res* 2012; 23: 426-427.
- Narayanan PV, Balachandran MK. Colonic obstruction after ingested gravel and stone. Asian Journal of Surgery 2012; 35: 96-98.
- 7. Andrus CH, Ponsky JL. Bezoars: classification, pathophysiology, and treatment. *Am J Gastroenterol* 1988; 83: 476-478.
- Lim RG, Rawlings AL, Schultz SL, Bradley LH, Hammad HT, Bechtold ML. Unusual cause of constipation: sunflower seeds bezoar. *Endoscopy* 2013; 45 Suppl 2 UCTN: E46.
- 9. Baran T, Ragip O, Abdulllah O, Naim K. Giant rectosigmoid lithobezoar in a child: four significant clues obtained from history, abdominal palpation, rectal examination and plain abdominal x-ray. *Europ J Radiol* 2004; 49: 23-24.
- Melchreit R, McGowan G, Hyams JS. "Colonic crunch" sign in sunflower-seed bezoar. N Engl J Med 1984; 310: 1748-1749.

Case Reports

Case reports will only be considered for unusual topics that add something new to the literature. All Case Reports should include at least one figure. Written informed consent for publication must accompany any photograph in which the subject can be identified. Figures should be submitted with a 300 dpi resolution when submitting electronically or printed on high-contrast glossy paper when submitting print copies. The abstract should be unstructured, and the introductory section should always include the objective and reason why the author is presenting this particular case. References should be up to date, preferably not exceeding 15.